



# Case Study

## Treatment of a Pressure Ulcer with CDO Therapy

### Dr. Christine Salcher, DPM

Sherman, Texas and Amyee McAlister, Healthline

Patient:	50 year old Caucasian female with a pressure ulcer that has progressively gotten larger, deeper, more malodorous, fibrotic, and necrotic
Comorbidities:	Diabetes, diabetic retinopathy & peripheral neuropathy
Age of Wound:	90 days
Days on Service:	55 days
Outcome:	Goals met. Wound healed. High patient satisfaction.
Previous Therapies	Multiple debridements, local wound care with various wound care products, and an attempt at primary closure

Day 0- Start of CDO



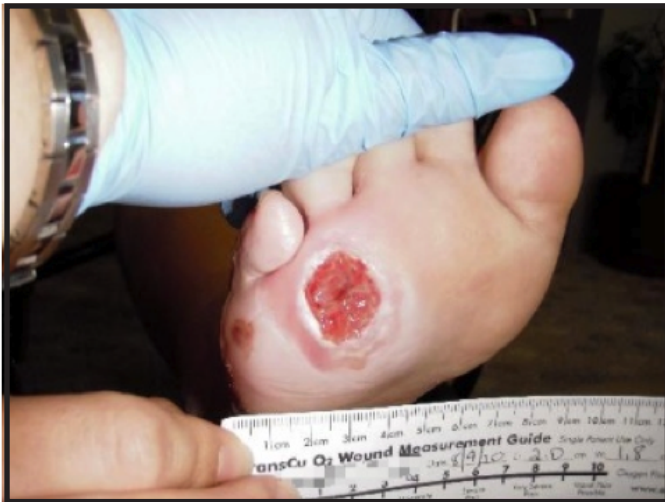

Day 55- End of CDO

